DOI: https://doi.org/10.25276/2410-1257-2020-4-40-43 УДК 617.731

# Расщепление наружной прямой и транспозиция внутренней прямой мышцы при параличе 3-й пары глазодвигательного нерва

# Бирсен Гокигит

Ассоциированный профессор офтальмологии, Университет медицинских наук, учебно-исследовательская больница Бейоглу, Стамбул, Турция

# Lateral Rectus Split Nasal Transposition For Complete CN 3rd. Palsy

### Birsen Gokyigit

Assoc. Prof. of Ophthalmology, University of Health Sciences, Beyoglu Research and Eye Hospital, Istanbul, Turkey

## ΡΕΦΕΡΑΤ

При полном параличе глазодвигательного аппарата добиться ортотропии в исходном положении очень трудно. Для этой цели было внедрено много методик. Наиболее успешные результаты были достиг-

Точка зрения. Восток – Запад. 2020;4:40-43.

#### ABSTRACT

In oculomotor complete paralysis, to achieve orthotropia in primary position is very difficult. For this purpose, many operation techniques were introduced. The most successful results were achieved from the

Point of View. East - West. 2020;4:40-43.

#### **INTRODUCTION**

The cranial nerve third (oculomotor) innervates 4 of 6 extraocular muscles. Therefore, in the complete paralysis of this nerve, the eyes are in extreme abduction, mild depression and intorsion with the effect of unaffected lateral rectus and superior oblique muscles. This problem, which is almost impossible to cure surgically, has always been very challenging in ophthalmology.

The aim of the treatment in this condition, if possible, is to maintain a binocular visual field even it will be just a small diplopia free area in primary position and to ensure that the affected eye is orthotropic in the primary position. In complete third nerve palsy, because the complete paralysis of medial rectus, inferior rectus, superior rectus and inferior oblique were present; operation methods such as recession-resection and muscle transposition, 'which are commonly used in partial muscle paralysis', are ineffective [1-4]. In some studies, the authors try to eliminate all lateral rectus function via either fixing the muscle lateral orbital wall [5, 6], or perform complete resection and relaxation of the muscle [7]. For more effective solution, another study prefer medial rectus nasal orbital wall fixation [8].

In cases where the superior oblique muscle is intact, the transposition of this muscle to the nasal medial rectus area by shortening the muscle, provides a partial treatment, but only a slight reduction in the deviation [9-11].

in this presentation.

Unfortunately, in many cases the 3rd and 4th nerves are affected together and the eye is in extreme exotropia with under effects of lateral rectus, which is the only healthy extraocular muscle.

Therefore, in complete third nerve palsies, the method to be selected in the cases are; either completely eliminating the effect of the lateral rectus and mechanically pulling the globe medially, or transposing the strength of the lateral muscle, the only muscle remaining intact, into the more commonly used medial rectus area.

Transposition of lateral rectus muscle to the medial side of globe was also used for many years by many of the authors with partial success [12-16]. The most successful results were obtained from the operation technique de-

ТОЧКА ЗРЕНИЯ. ВОСТОК - ЗАПАД • POINT OF VIEW. EAST - WEST• № 4 • 2020

нуты с помощью методики операции, описанной в 2013 году Гокигит. В этой операции только расщепленная латеральная прямая мышца в носовой части была транспонирована в медиальную область прямой мышцы. В статье представлена методика проведения операции, ее модификации и другие исследования на эту тему.

operation technique described in 2013 by Gokyigit. In this operation,

only the split lateral rectus in the nasal side was transposed to the medial rectus insertion area. The operation technique, its

modifications and the other studies on this subject were evaluated

scribed in 2013 by us [17]. Our innovation is splitting of the lateral rectus and placing the muscle halves pre-equatorial area just medial.

#### **Operation technique**

In this technique, lateral rectus is divided horizontally about 15 mm almost equal two parts of the muscle up to posterior septum of the globe by putting two different 6/0 vicryl or non-absorbable suture separately and releasing from their insertion. Transposing the superior and inferior halves of the lateral rectus muscle anterior to the vortex veins and approximately 0-1 mm from the superior and inferior edges of the MR muscle, respectively. In our published series, which included 10 patients, the pre-operative deviation varied between 45° and 90°. Of these, 5 had a postoperative alignment within 10° of orthotropia. However, we noted an under correction and a need for medial rectus strengthening in half of our cases. In 3 patients, we combined this technique with a subsequent medial rectus strengthening procedure, we suggested that this is more likely to give long-term benefit in contrast to reses-resect procedure, because there was no longer any opposing force from the lateral rectus. We had reported an overall 3.7° improvement in vertical alignment. Post-operative superior and inferior aspects are shown in Fig. 1. Preoperative and postoperative gaze positions of a patient are shown in Fig. 2 and preoperative, early postoperative and late postoperative nine gaze positions of another patient are shown in Fig. 3.

Just a year later Shah et al [18] had improved the Gokyigit's split lateral rectus transposition operation, by enabling a patient-specific fine-tuning of both horizontal and vertical alignment during surgery, in the recovery room, and up to 1 week later, if required.

In same year Sukhija et al [19] published their results with split nasal transposition of lateral rectus operations for complete CN3rd palsy cases.

In 2015, Chaudhry and Demer [20] studied split arms' position and the effect of this movement to the pulleys with MRI. They showed postoperative lateral rectus pulley movement, following split lateral rectus nasal transposition.

In 2016 Saxena et al [21] introduced their own modifications in split lateral rectus nasal transposition operation for complete CN 3rd palsy. The modi-

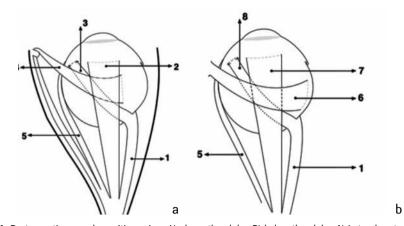

**Fig. 1.** Postoperative muscle positions view: A) above the globe; B) below the globe. 1) Lateral rectus muscle; 2) Superior rectus muscle; 3) Superior half of the lateral rectus muscle; 4) Superior oblique tendon; 5) Medial rectus muscle, 6) Inferior oblique muscle; 7) Inferior rectus muscle; 8) Inferior half of the lateral rectus muscle; 8) Inferior half of the lateral rectus muscle; 9) Inferior

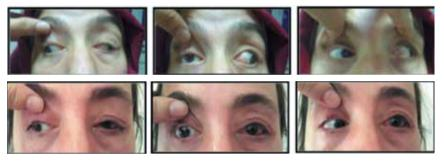

**Fig. 2.** Pre- and postoperative photographs of a patient with right complete oculomotor nerve palsy. Her preoperative 70° left exotropia was improved to orthotropia after surgery. Above, before transposition surgery, below at 1 month after surgery

fied technique involves splitting of the lateral rectus into two halves followed by transposing and attaches them at the superior and inferior edge of the medial rectus insertion, respectively. Placing non-absorbable sutures to fix each split belly of the transposed muscles to the sclera at the equator adjacent to the medial rectus follows this.

In 2016, another study published and named modified technique for medial transposition of split lateral rectus muscle. By Erbagci et al [22] there were 8 eyes of 6 patients in their paper. The mean primary position horizontal deviation, which was  $74.1\pm10.2$  PD before the surgeries, reduced to  $10.8\pm6.6$  PD after at least 6 months following the surgeries (p<0.001).

Simplified approach of Gokyigit's technique for complete CN 3rd palsy series published in 2018 by Aygit [23]. In this series there were 8 patients. The surgical technique was same as Gokyig-

it's technique except the arms of lateral rectus were not passed through under the oblique muscles but only under the rectus muscles. This simplified application is shown in *Fig. 4*.

Final deviation from 0 to 14 PD was considered a successful result. The mean preoperative deviation was –  $42.5\pm2.7$  PD, which decreased to –  $1.7\pm2.6$  PD after the operation. In this study the results was statistically significant (p=0.026).

Transient choroidal effusion following medial transposition of split lateral rectus muscle for complete oculomotor nerve palsy was first described in Shah's paper in one of their cases. This case's effusion was resolved in a few days without any additional treatment. In 2017 Sorenson [24] published his one case with central serous chorioretinopathy (CSCR). Their case was 45 years old with A Type personality. No intervention was performed. Over the

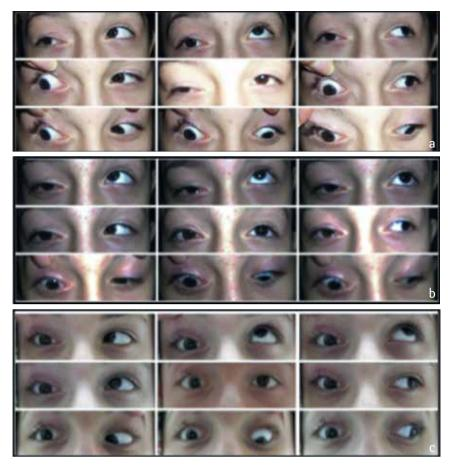

**Fig. 3.** Pre- and postoperative photographs of a patient with right oculomotor nerve palsy (case 10): A) before transposition surgery; B) at 1 month after surgery; C) at 12 months after surgery. Preoperative 45° right exotropia was improved to orthotropia after surgery. The ocular movements, including adduction, elevation, and depression remained restricted; restriction of abduction was –4

ensuing 5 weeks the sub-retinal fluid reabsorbed.

Basiakos et al [25] analyzed a consecutive series of 29 patients operated by one single experienced surgeon retrospectively and examined the results according to a specific operative and perioperative protocol. Surgery was performed like Gokyigit method. They noted 33.3% of their cases developed transitory serous retinal detachment with varying time of onset and extent.

Bagheri et al [26] use the split lateral rectus nasal transposition in another way. In their operation, the split lateral rectus muscle's superior and inferior halves were transposed to the medial parts of globe via passing under the superior rectus and inferior rectus similarly Gokyigit method, but they do not sutured to sclera but they sutured the split and resected medial rectus distal parts superior and inferior halves. Than these connected muscles re-sutured medial rectus insertion.

Largest series about split lateral rectus nasal transposition was introduced during 2018 ISA-AAPOS joint meeting by Dodd et al [27]. There were total 38 eyes of 32 patients' results in this worldwide study, which 22 cases were from our institution. The median pre-operative deviation was an exotropia measuring 65 prism diopters (between 55-90 PD). Final post-op alignment was excellent, measuring within 7 (0,12.5) prism diopters of orthotropia.

Tsai and Fang [28] reported their experience in the management of a complete oculomotor nerve palsy with a previous failed surgery. The lateral rectus muscle was split in half, and then joined end-to-end with fascia strips with a non-absorbable suture. They aimed to gain enough elongations to reach medial rectus insertion.

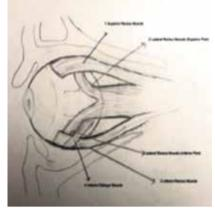

Fig. 4. The postoperative muscle positions above and below the globe

We have presented results of both their original and simplified operation methods in ESA meeting in 2019 [29]. There were total 32 eyes in our evaluations.

Now we have 36 patients with 43 eyes in our archive. We have great success in our series with 92% achievements.

#### CONCLUSION

After the evaluation of all these studies, it may be concluded that nasal transposition of split lateral rectus and all kinds of its modifications should be considered as very successful operation choices for treatment of complete CN 3rd palsy.

#### REFERENCES

1. Von Noorden GK, Campos EC. Paralitic Strabismus. Binocular Vision and Ocular Motility. 6th ed. Mosby, St Louis; 2002: 414– 457.

2. Metz HS. 20th Annual Frank Costanbader Lecture: muscle transposition surgery. J Pediatr Ophthalmol Strabismus. 1993; 30: 346–353.

3. Daniell MD, Gregson RM, Lee JP. Management of fixed divergent squint in third nerve palsy using traction sutures. Aust N Z J Ophthalmol. 1996; 24: 261–265.

4. Khaier A, Dawson E, Lee J. Traction sutures in the management of long- standing third nerve palsy. Strabismus. 2008; 16: 77–83.

5. Morad Y, Kowal L, Scott AB. Lateral rectus muscle disinsertion and re- attachment to the lateral orbital wall. Br J Ophthalmol. 2005; 89: 983–985. 6. Franzco JM. An adjustable medial orbital wall suture for third nerve palsy. Clin Exp Ophthalmol. 2004; 32: 460–461.

7. Sato M, Maeda M, Ohmura T, Miyazaki Y. Myectomy of lateral rectus muscle for third nerve palsy. Jpn J Ophthalmol. 2000;44:555-558.

8. Saxena R, Sinha A, Sharma P et al. Precaruncular periosteal anchor of the medial rectus, a new technique in the management of complete external third nerve palsy. Orbit. 2006; 25: 205-208.

9. Scott AB. Transposition of the superior oblique. Am Orthopt J. 1977; 27:11-14.

10. Young TL, Conahan BM, Summers CG, et al. Anterior transposition of superior oblique tendon in management of oculomotor palsy and its influence on postoperative hypotropia. J AAPOS. 2000;37:149-55.

11. Saunders RA, Rogers GL. Superior oblique transposition for third nerve palsy. Ophthalmology, 1982; 89: 310-316.

12. Taylor JN. Surgical management of oculomotor nerve palsy with lateral rectus transplantation to the medial side of globe. Aust N Z J Ophthalmol. 1989;17:27-31.

13. Taylor JN. Transplantation of the lateral rectus muscle to the medial side of the globe in third nerve palsy. Aust N Z J Ophthalmol. 1993;21(4):282.

14. Morad Y, Nemet P. Medial transposition of the lateral rectus muscle in combined third and fourth nerve palsy. J AAPOS. 2000; 4(4):246-247.

15. Graf M, Lorenz B. Inferior-nasal transposition of the lateral rectus muscle for third nerve palsy. Klin Monbl Augenheilkd. 2010; 227(10):804-808.

16. KaufmannH. "Lateralissplitting" in total oculomotor paralysis with trochlear nerve paralysis [in German]. Fortschr Ophthalmol. 1991; 88(3):314-16.

17. Gokyigit B, Akar S, Satana B, Demirok A, Yilmaz OF. Medial transposition of a split lateral rectus muscle for complete oculomotor nerve palsy. J AAPOS. 2013; 17(4):402-410.

18. Shah AS, Prabhu SP, Sadiq MA, Mantagos IS, Hunter DG, Dagi LRю Adjustable nasal transposition of split lateral rectus muscle for third nerve palsy. JAMA Ophthalmol. 2014 132(8):963-969.

19. Sukhija J, Kaur S, Singh U. Nasal lateral rectus transposition combined with medial rectus surgery for complete oculomotor nerve palsy. J AAPOS. 2014;18(4): 395-6.

20. Chaudhuri Z1, Demer JL. Magnetic resonance imaging of bilateral split lateral rectus transposition to the medial globe. Graefes Arch Clin Exp Ophthalmol 2015

21. Erbagci I, Öner V, Čoskun E, Okumus S. A New Surgical Treatment Option for Chronic Total Oculomotor Nerve Palsy: A Modified Technique for Medial Transposition of Split Lateral Rectus Muscle. J Pediatric Ophthalmol Strabismus. 2016 May 1;53(3): 150-154.

22. Saxena R, Sharma M, Singh D, Sharma P. Full tendon medial transposition of lateral rectus with augmentation sutures in cases of complete third nerve palsy. Br J Ophthalmol. 2018 Jun; 102(6):715-717.

23. Aygit ED, Inal A., Ocak OB, Celik S, Fazıl K, Yildiz BK, Taskapili M, Gokyigit B. Simplified approach of Gokyigit's technique for complete cranial nerve third palsy. Int Ophthalmol. 2019 Jan; 39(1):111-16. 24. Sorenson R, Soni A. Central serous chorioretinopathy following medial transposition of split lateral rectus muscle for complete oculomotor nerve palsy. J AAPOS. 2017;21(2): 161-162.

25. Basiakos S, Graf M, Preising MN, Lorenz B. Splitting of the lateral rectus muscle with medial transposition to treat oculomotor palsy; a retrospective analysis of 29 consecutive cases. Graefes Arch Clin Exp Ophthalmol. 2019 Sep; 257(9): 2005-2014.

26. Bagheri A, Feizi M, Sahebghalam R, Yazdani S. Lateral Rectus-Medial Rectus Union: A New Surgical Technique for Treatment of Complete Third Nerve Palsy. J Pediatric Ophthalmol Strabismus. 2019 Jan 23;56(1): 10-18.

27. Dodd MM, Shah A, Mantagos J, Gokyigit B, Hunter D., Dagi L. Long-term outcomes of Adjustable Nasal Transposition of Split Lateral Rectus Muscle for Third Nerve Palsy- An International perspective ISA-AAPOS 2018 annual meeting Washington DC programme book. 2018 p. 36.

28. Tsai CB, Fang CL. Fascia lata augmented nasal transposition of split lateral rectus in complete oculomotor nerve palsy with a previous failed surgery. Eur J Ophthalmol. 2019 Aug.

29. Gokyigit B., Ocak OB, Demet ED, Inal A, Gurez C, Celik S, Huseyinhan Z. Long termresults of split lateral rectus nasal transposition in complete third nerve palsy; mperison of original and simplified techniques in 32 patients. 40th. ESA meeting Helsinki, Finland programme and abstract book. 2019 p. 50.